JPUMHS 2021; 11(01)

GINGER (ZINGIBER OFFICINALE ROSCOE) SUPPRESSES OBESITY AND INFLAMMATION IN FAT INDUCED WISTAR ALBINO RATS

Qurat ul Ain¹, Farheen Shaikh², Tabinda Taqi³, Noor ul Ain⁴, Rida e Zenab⁵, Mumtaz Solangi⁶.

ABSTRACT

Objectives: To determine and compared the impact of ginger on mucosa of small intestine of normal and obese Wistar albino rats. **Methodology:** This animal study was conducted at the Anatomy department of PUMHSW, Nawabshah with collaboration of department of Animal Resource Center of SAU (AHVS-SAU), Tando Jam. The duration of study was 6 months from January to June 2018. Total Sixty (60) healthy male adult Wistar Albino rats (WARs) with body weight (BW) of 180.0 – 220.0 gm were selected. Rats were taken from the AHVS-SAU Tando Jam. The WARs were divided into 3-groups; 20 rats were in each group. Control group WARs were fed a normal diet, Group-B HF-diet provoked group and Group-C Ginger treated group of rich fatty diet. Animals were sacrifice as study was completed and pieces of the small intestine and were fixed in 10.0% formalin for 24 hours, and embedded in paraffin. Findings of all group animals were recorded. A pre-designed proforma was used for the collection and documentation of data during research. SPSS 22.0 was used to analyse data.

Results: In present study we found significant difference declined in the body weight of WARs after consumption of ginger among groups(p<0.001). whereas histomoprholgical picture is slight different in HFD group and experimental group as compared to normal architecture of mucosa of small intestine (p<0.05). The very slightly inflammation was observed in small intestinal mucosa in HFD group as compared to control but the mucosa of small intestine of ginger consumption group almost normal (p<0.05). **Conclusion:** The present study concluded that ginger plays an antioxidant role on inflammation and mucosa of small intestine in obese WARs as compare to normal healthy WARs. **Keywords:** Ginger, High fatty diet, Small intestine

How to cite this article: Qurat ul Ain¹ Shaikh F² Taqi T³ Noor ul Ain⁴ Rida e Zenab⁵ Solangi M^{6.} GINGER (*ZINGIBER OFFICINALE ROSCOE*) SUPPRESSES OBESITY AND INFLAMMATION IN FAT INDUCED WISTAR ALBINO RATS. *JPUMHS*; 2021:11:01,110-113. http://doi.org/10.46536/jpumhs/2021/11.01.302

- 1. Lecturer in Anatomy of Department Peoples University of Medical and Health Sciences for women Nawabshah-Shaheed Benazir Abad, Sindh, Pakistan.
- 2. Assistant Professor Biochemistry Department of Biochemistry, Peoples University of Medical and Health Sciences for women Nawabshah-Shaheed Benazir Abad, Sindh, Pakistan.
- **3.** Associate Professor Physiology Peoples University of Medical and Health Sciences for women Nawabshah-Shaheed Benazir Abad, Sindh, Pakistan.
- 4. Medical Officer ENT Department Peoples Medical Hospital (PMH) Nawabshah-Shaheed Benazir Abad, Sindh, Pakistan
- **5.** Gynaecology and Obstetrics Department Peoples Medical Hospital (PMCH) Nawabshah-Shaheed Benazir Abad, Sindh, Pakistan
- 6. SMO KHAIRPUR MIRS

Corresponding Author: Farheen Shaikh, Department of Biochemistry PUMHSW, SBA. Cell # 03319979111. <u>Shaikhfarheen14@gmail.com</u>,

Received on: Nov 26 2020, Accepted On 15 March 2021, Published On 31 March 2021

INTRODUCTION

Ginger (Zingiber officinale Roscoe), has been commonly used spice and as herbal medicine since long years¹. Ginger is used to treat some common diseases, such as cold, emesis, nausea and headache². Ginger contain many bioactive phenolic compounds, which are mainly gingerols, shogaols, and paradols.³ These bioactive compounds act as an antiinflammatory, antioxidant and antimicrobial agents.⁴ It is also used as to prevent the obesity, Type-II diabetes mellitus respiratory disorder.⁵ The ginger was effective for protection against oxidative stress, which is mediated by interleukin-1 β .⁶ It stimulates the gene expressions for several antioxidant enzymes and reduced the generation of ROS and lipid peroxidation.⁷ ulcerative colitis is inflammatory bowel disease promoted by the abnormal immune reaction of the pathogens in the cell and

intestinal flora results in an inflammation of digestive tract.^{8,9} Several studies have revealed in an animal model that ginger constituents beneficial effects having in digestion, absorption, relieve constipation and flatulence in the GIT by increasing the activity of the smooth muscle and lessen nausea and vomiting.¹⁰ The inflammation is mediated by prostaglandin, cytokines or interleukins. These inflammatory markers are synthesized by eicosanoids stimulation, which is caused by phospholipases A2 activity. ^{11,12} Gingerol or shogaol bioactive agents of ginger inhibit prostaglandin and leukotriene biosynthesis through suppression of arachidonic acid synthesis.13 In present study, we elucidate and compared the effect of ginger small intestinal on mucosa and histomorphological changes among normal, HFD Wistar albino and ginger consume group. Objectives: To determine and compared the

impact of ginger on mucosa of small intestine of normal and induced inflammation in Wistar albino rats.

MATERIALS AND METHODS:

A experimental study was conducted at the Department of Animal Husbandry and Veterinary Sciences Sindh Agriculture Tando Jam and the Anatomy University department of Peoples University of Medical and Health Sciences for Women (PUMHSW) Nawabshah, SBA. The duration of study was six (6) months from January to June 2018. The 60 Male Wistar Albino rats with body weight (BW) of 170-220 gms were selected, whereas females Wistar Albino rats and BW <170 gm or >220gm were excluded from the study. Present study was performed after approval by the ethical Committee, PUMHSW, SBA. Rats were acquired from the Animal Resource Center of SAU Tando jam. After the approval from ECR of PUMHSW, experiments were carried out on adult male WARs. Six animals per cage were housed in a temperature-controlled room (22± 2° C) and humidity (55%±5%), and a 12-hours circadian rhythm. The animals were on proposed food & water ad libitum. The selected animals for present study were divided into three groups as: Group A (n=20): served as a Control group, Group B (n=20): Inflammation provoked by DSS group and Group C (n=20): Ginger treated group. Findings of all group animals were recorded. A pre-designed proforma was used for the collection and documentation of data during research. SPSS 22.0 was used to analyse data. ANOVA (Tuckey) test was applied and results were shown as mean and standard deviation.

The Diet Composition of normal control rats: 50 % carbohydrates,33% Fat, 10% protein, 3.5% mineral mixture, 1 % vitamin mixture, 1.5% methionine and 1 % fiber.¹⁴

RESULTS:

According to histological morphology, all animals of Group-A were normal, whereas HFD groups was showing mild inflammation of mucosa of small intestine, but experimental groups mucosa has almost shown no any inflammation. Findings were statistically significant and shown in Graph -1 and in Figure 1. The degree of inflammation was graded as Mild (+1), Minor infiltration in the submucosa, presence of goblet cells, and slight elongation of the crypts whereas large infiltration of leukocytes in the mucosa and submucosal was considered as Moderate (+2), and infiltration of leukocytes in the muscular layer, disruption of cell lining and absence of goblet cell or payer patches considered asSevere (+3).infiltration of leukocytes in the muscular layer, submucosa, and mucosa, and no goblet or payer patches were seen and disruption of cell lining. But our study shows no severe inflammation as shown in Table-1.

Table -1 Frequency of Distribution of Inflammation in Experimental Animals Before and afterGinger Consumption				
Degree of Inflammation	Experimental Animal (n=60)	Frequency (%)	Mean ±Std	P value
No any Inflammation	38	63.3		
Mild	14	23.3	1.53±0.81	<0.03
Moderate	6	10.0		
Severe	2	3.3		

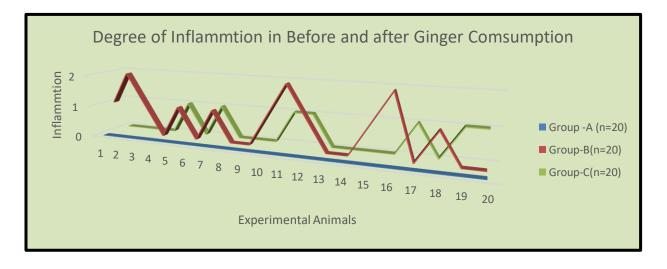

Graph -1 Degree of Inflammation in Experimental Animals Before and after Ginger Consumption

JPUMHS 2021; 11(01)

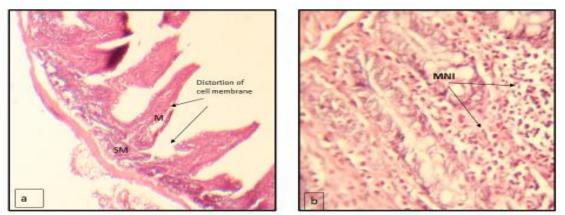

Figure-1: Mononuclear Infiltrate (MNI) and Vascular Congestion in the mucosa of Small Intestine of the (a) and (b) Induce HFD Group of Wistar Albino Rat (40x).

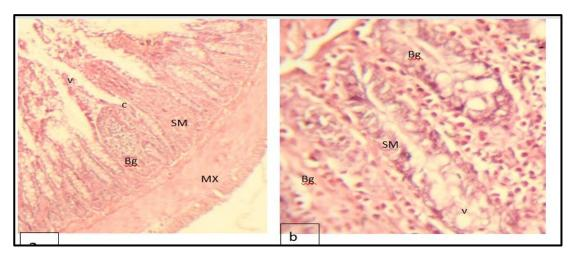

Figure-2 Effects of Ginger on Small Intestine After Consumption of Ginger in WAR (a)-Subside Monoinfiltration in HFD-Group (b)- Experimental Group

DISCUSSION

The present study results showed that HFDinduced intestinal inflammation, but the ginger systematic relief the local and inflammation.Duan Y et al.,15 revealed by their experiment on murine and revealed that HFD is a causaticve factors of many diseases. Gruber L et al., ¹⁶and Dinh CH et al., ¹⁷ revealed that HFDinduced obesity and associated consequences such as increased cytokine and adipokine levels which causes inflammation. Our study results have similar observations with above mentioned study on mouse model that HFD enhance the body weight and also causes inflammation of mucosa of small intestine.

Al Hroob AM*et al.*,¹⁸reported that ginger has benefical effects on small intetine and help in reduction of inflammtion not only mucosa of small intetsine but alos effects on other tissues, present study result was showing that after consumption of ginger the inflammtion is reduced.

Kims *et al.*,¹⁹ reported that ginger extract reduced body weight and reduced size of adipocytes, our results consistent with previous studies.

Habib *et al.*²⁰ reported that ginger extract can lessen the gene expression for the synthesis of NF κ B and TNF- α in rats with liver cancer. But our study on HFD and we found beneficial effects inflamed mucosa of intestine ginger. Lantz *et al.*²¹ revealed that gingerols can inhibit lipoxygenase pathway and shogaol inhibit

cyclooxygenase pathway and inhibit inflammation. These data demonstrate that important compounds in ginger are capable of inhibiting the prostaglandin production and we found similar finding in our present study.

CONCLUSION

The present study concluded that ginger consumption had a significant impact on the reduction of body weight in HFD WARs and also beneficial effects on intestinal mucosa and reduced inflammation.

ACKNOWLEDGMENT: Authors would like to thanks staff members and of Anatomy Department PUMHSW, Nawabshah, SBA and technical staff of Animal Resource Center of SAU Tando jam, who assisted me in all stages of present study.

CONFLICT OF INTEREST: No any. **FUNDING:** No any.

REFERENCES

- 1. Ali B, Blunden G, Tanira M, Nemmar A. Some phytochemical, pharmacological and toxicological properties of ginger (Zingiber officinales Rosc); a review of recent research. Food Chem Toxicol 2008; 46: 409-420.
- Tanweer S, Mehmood T, Zainab S, Ahmad Z, Shehzad A. Comparison and HPLC quantification of antioxidant profiling of ginger rhizome, leaves and flower extracts. Clin Phytoscience. 2020;6(1):1–12.

- Buettner R, Schölmerich J, Bollheimer LC. High-fat diets: modeling the metabolic disorders of human obesity in rodents. Obesity. 2007;15(4):798-808.
- Saravanan G, Ponmurugan P, Deepa MA, Senthilkumar B. Anti-obesity action of gingerol: effect on lipid profile, insulin, leptin, amylase and lipase in male obese rats induced by a high-fat diet. Journal of the Science of Food and Agriculture. 2014;94(14):2972-7.
- 5. Tzeng TF, Liu IM. 6-Gingerol prevents adipogenesis and the accumulation of cytoplasmic lipid droplets in 3T3-L1 cells. Phytomedicine. 2013;15;20(6):481-7.
- 6. Li C, Zhou L. Inhibitory effect 6-gingerol on adipogenesis through activation of the Wnt/ β -catenin signaling pathway in 3T3-L1 adipocytes. Toxicology in Vitro. 2015;25;30(1):394-401.
- Suk S, Seo SG, Yu JG, Yang H, Jeong E, Jang YJ, et al. A Bioactive Constituent of Ginger, 6-Shogaol, Prevents Adipogenesis and Stimulates Lipolysis in 3 T 3-L 1 Adipocytes. Journal of food biochemistry. 2016;40(1):84-90.
- 8. Naidu PB, Uddandrao VS, Naik RR, Suresh P, Meriga B, Begum MS, et al. Ameliorative potential of gingerol: Promising modulation of inflammatory factors and lipid marker enzymes expressions in HFD induced obesity in rats. Molecular and cellular endocrinology. 2016;5; 419:139-47.
- Ghasemzadeh A, Jaafar HZE, Rahmat A, Wahab PEM, Halim MRA. Effect of Different Light Intensities on Total Phenolics and Flavonoids Synthesis and Anti-Oxidant Activities in Young Ginger Varieties (Zingiber officinale Roscoe). Int J Mol Sci. 2010;11(10):3885–97.
- Mansour MS, Ni YM, Roberts AL, Kelleman M, RoyChoudhury A, St-Onge MP. Ginger consumption enhances the thermic effect of food and promotes feelings of satiety without affecting metabolic and hormonal parameters in overweight men: a pilot study. Metabolism. 2012;1;61(10):1347-52.
- Ebrahimzadeh Attari V, Asghari Jafarabadi M, Zemestani M, Ostadrahimi A. Effect of *Zingiber officinale* Supplementation on Obesity Management with Respect to the Uncoupling Protein 1 -3826A>G and ß3adrenergic Receptor Trp64Arg Polymorphism. Phyther Res. 2015; 29(7):1032–9.
- 12. Ebrahimzadeh Attari V, Ostadrahimi A, Asghari Jafarabadi M, Mehralizadeh S,

Mahluji S. Changes of serum adipocytokines and body weight following Zingiber officinale supplementation in obese women: a RCT. Eur J Nutr. 2016; 55(6):2129–36.

- 13. Thomson M, Profile S, Al-Qattan KK, Ali M. Anti-diabetic and hypolipidemic properties of ginger (Zingiber officinale) in streptozotocin-induced diabetic rats Effect of garlic on ACE and AngII modulations in STZ-induced diabetic rat View project biochemistry View project. Artic Br J Nutr. 2006:5; 2502.
- 14. Saravanan G, Ponmurugan P, Deepa MA, Senthilkumar B. Anti-obesity action of gingerol: Effect on lipid profile, insulin, leptin, amylase and lipase in male obese rats induced by a high-fat diet. J Sci Food Agric. 2014;94(14):2972–7.
- Duan Y, Zeng L, Zheng C, Song B, Li F, Kong X, et al. Inflammatory links between high fat diets and diseases. Front Immunol. 2018 Nov 13;9:2649.
- 16. Gruber L, Kisling S, Lichti P, Martin FP, May S, Klingenspor M., et al., High fat diet accelerates pathogenesis of murine crohn's disease-like ileitis independently of obesity. PLoS ONE (2013) 8: e71661. 10.
- 17. Al Hroob AM, Abukhalil MH, Alghonmeen RD, Mahmoud AM. Ginger alleviates hyperglycemia-induced oxidative stress, inflammation and apoptosis and protects rats against diabetic nephropathy. Biomed Pharmacother. 2018 Oct 1;106:381–9.
- Dinh CH, Yu Y, Szabo A, Zhang Q, Zhang P, Huang XF. Bardoxolone methyl prevents high-fat diet-induced colon inflammation in mice. Journal of Histochemistry & Cytochemistry. 2016;64(4):237-55.
- 19. Kim S, Lee MS, Jung S, Son HY, Park S, Kang B, et al. Ginger extract ameliorates obesity and inflammation via regulating MicroRNA-21/132 expression and AMPK activation in white adipose tissue. Nutrients [Internet]. 2018 Nov 1 [cited 2020 Oct 16];10(11).
- Habib SH, Makpol S, Abdul Hamid NA, Das S, Ngah WZ, Yusof YA. Ginger extract (Zingiber officinale) has anti-cancer and anti-inflammatory effects on ethionineinduced hepatoma rats. Clinics (Sao Paulo) 2008; 63:807–13.
- Lantz RC, Chen GJ, Sarihan M, Sólyom AM, Jolad SD, Timmermann BN. The effect of extracts from ginger rhizome on inflammatory mediator production. Phytomedicine. 2007; 14:123–8.